

CORRECTION**Open Access**

Correction to: Open reduction and internal fixation with cables for the variant A_{GT} Periprosthetic fracture: a case report and literature review

Meng-Qiang Fan^{1,2†}, Xiao-Lei Chen^{3†}, Yong Huang^{4*} and Jie-Feng Huang^{1,2*}

Correction to: *Arthroplasty* 2, 10 (2020)

<https://doi.org/10.1186/s42836-020-00029-5>

In the original publication of this article [1], Fig. 5 needs to be revised. The updated Fig. 5 is shown below.

Author details

¹Department of Orthopaedics, The First Affiliated Hospital of Zhejiang Chinese Medical University, 54 Youdian Road, Shangcheng District, Hangzhou 310006, China. ²The First Clinical College, Zhejiang Chinese Medical University, Hangzhou 310006, Zhejiang, China. ³Basic Medical College, Shanghai University of Traditional Chinese Medicine, Shanghai 201203, China. ⁴Department of Orthopaedics, Hospital of Chengdu University of Traditional Chinese Medicine, 39 Shi'erqiao Road, Jinniu District, Chengdu 610072, China.

Published online: 05 May 2020

Reference

1. Fan, et al. Open reduction and internal fixation with cables for the variant A_{GT} Periprosthetic fracture: a case report and literature review. *Arthroplasty*. 2020;2:10 <https://doi.org/10.1186/s42836-020-00029-5>.

The original article can be found online at <https://doi.org/10.1186/s42836-020-00029-5>.

* Correspondence: hyboneshakalaka@126.com; 40983285@qq.com

†Meng-Qiang Fan and Xiao-Lei Chen contributed equally to this work.

⁴Department of Orthopaedics, Hospital of Chengdu University of Traditional Chinese Medicine, 39 Shi'erqiao Road, Jinniu District, Chengdu 610072, China

¹Department of Orthopaedics, The First Affiliated Hospital of Zhejiang Chinese Medical University, 54 Youdian Road, Shangcheng District, Hangzhou 310006, China

Full list of author information is available at the end of the article



© The Author(s). 2020 **Open Access** This article is licensed under a Creative Commons Attribution 4.0 International License, which permits use, sharing, adaptation, distribution and reproduction in any medium or format, as long as you give appropriate credit to the original author(s) and the source, provide a link to the Creative Commons licence, and indicate if changes were made. The images or other third party material in this article are included in the article's Creative Commons licence, unless indicated otherwise in a credit line to the material. If material is not included in the article's Creative Commons licence and your intended use is not permitted by statutory regulation or exceeds the permitted use, you will need to obtain permission directly from the copyright holder. To view a copy of this licence, visit <http://creativecommons.org/licenses/by/4.0/>.



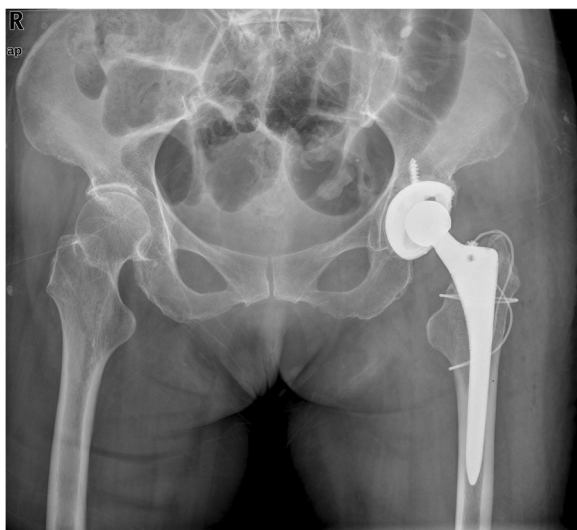

Fig. 5 Anteroposterior radiograph 2 years after ORIF showed reduction and fixation of the fracture, the fracture healed well, and the stem was stabilized